



1 / 17

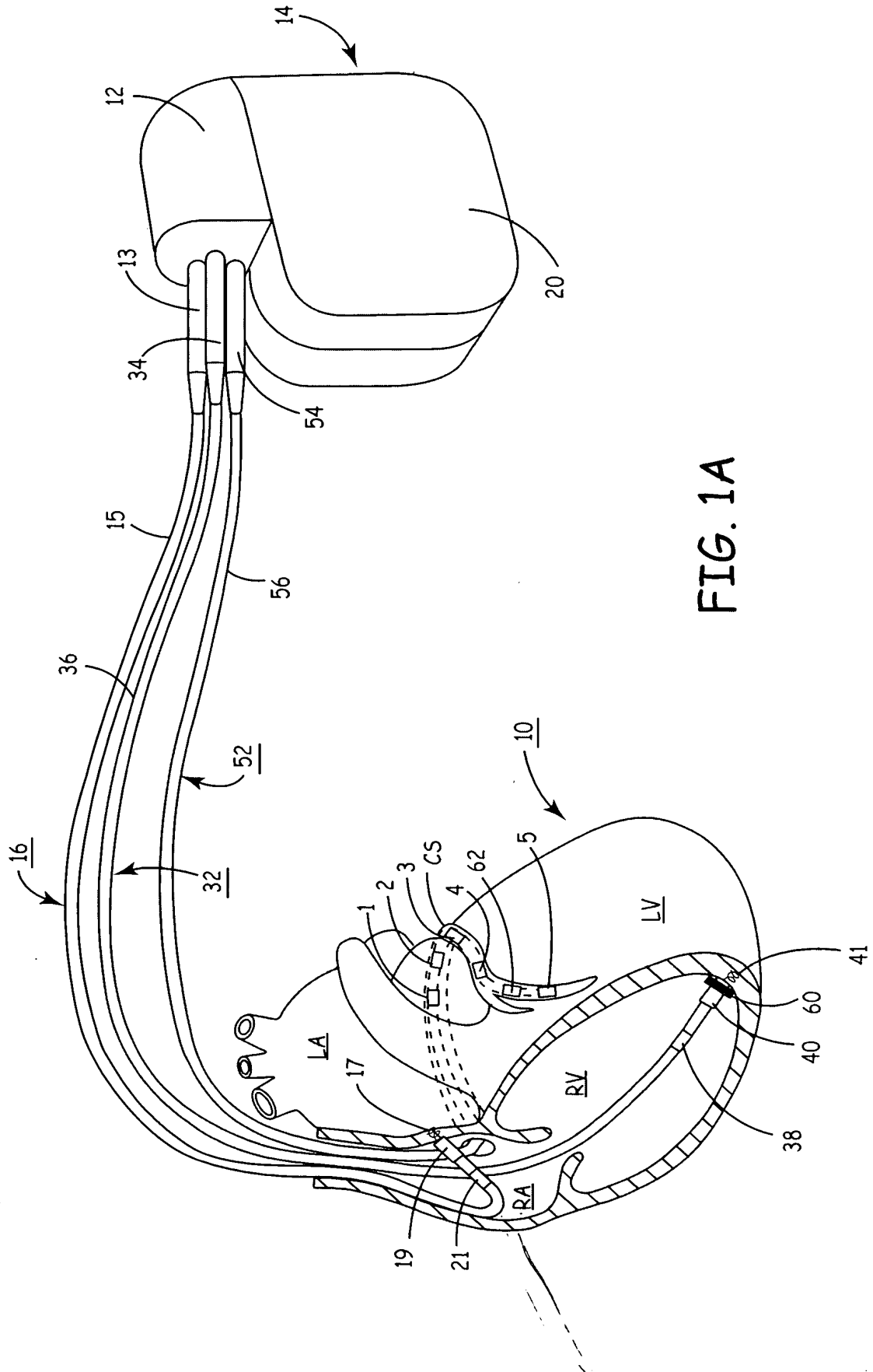

FIG. 1A

2/17



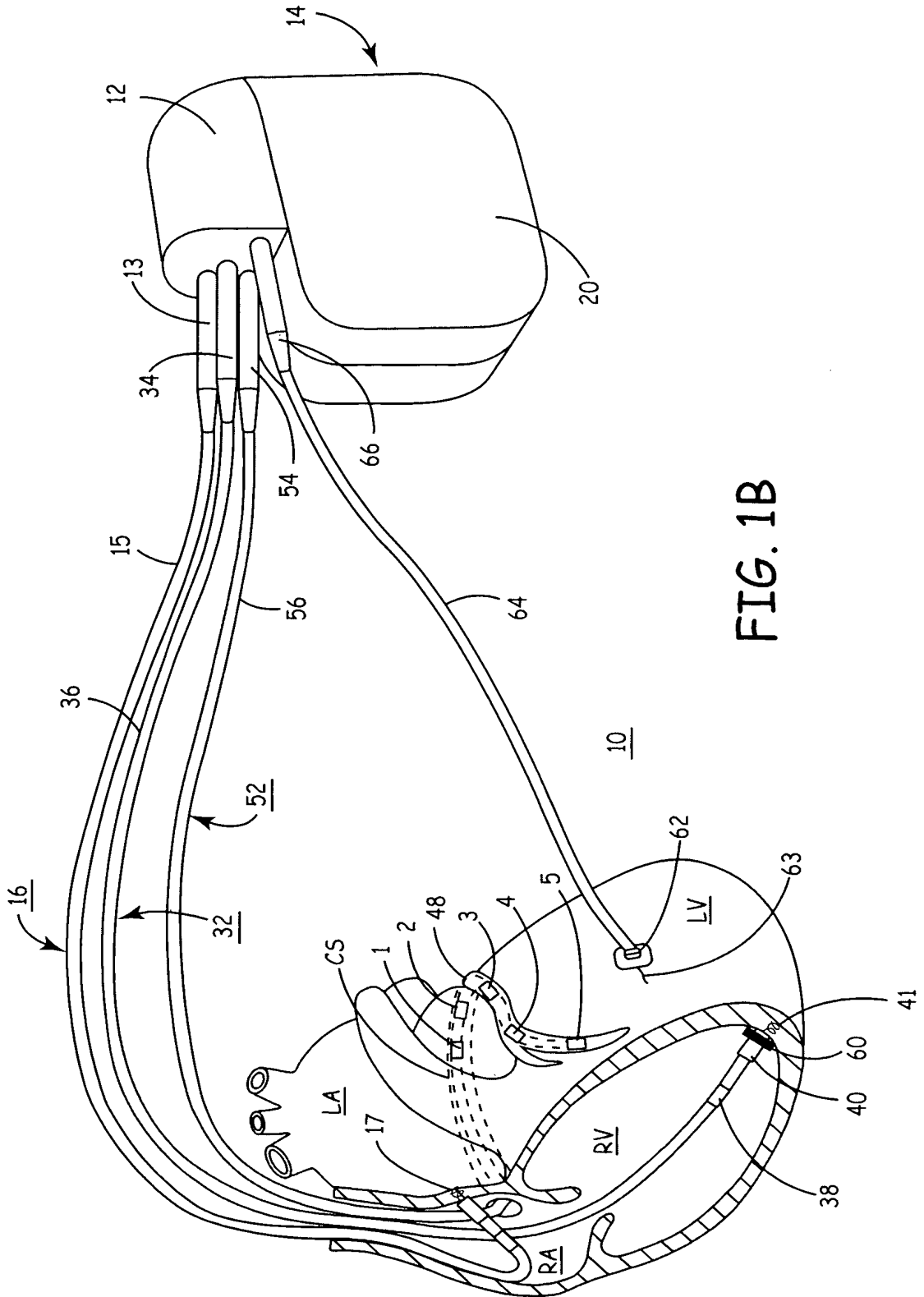

3/17

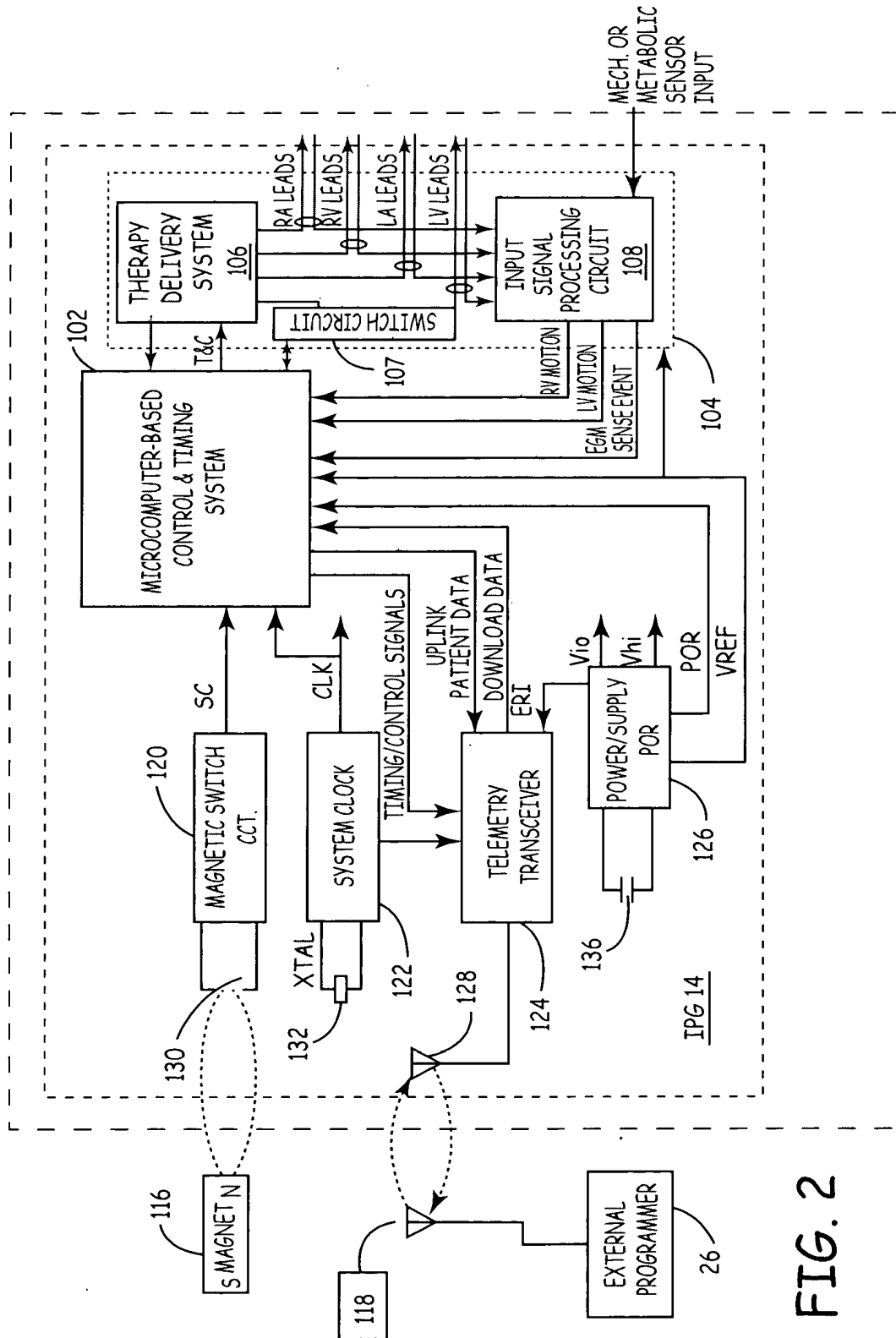

FIG. 2

4/17



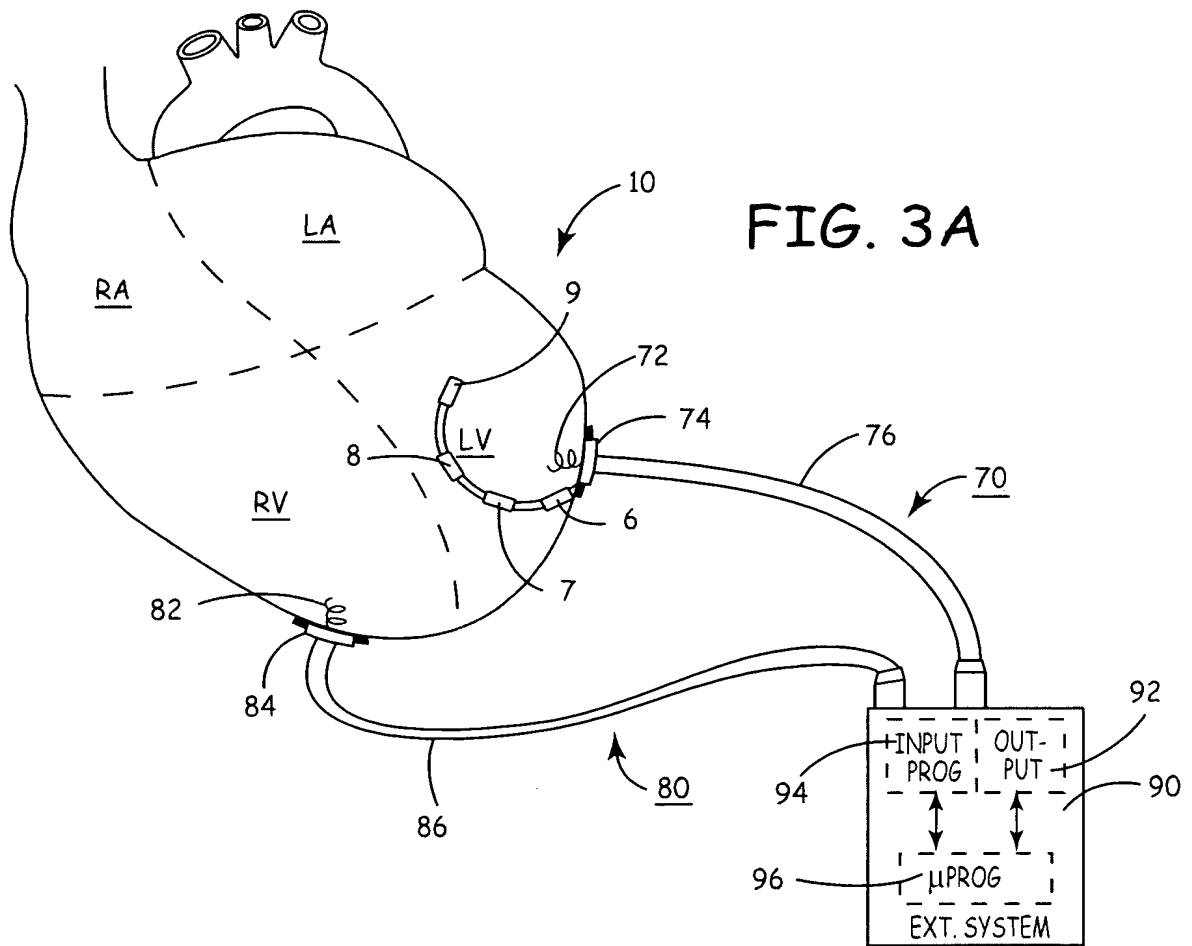

5/17

CORONARY ARTERY TERRITORIES

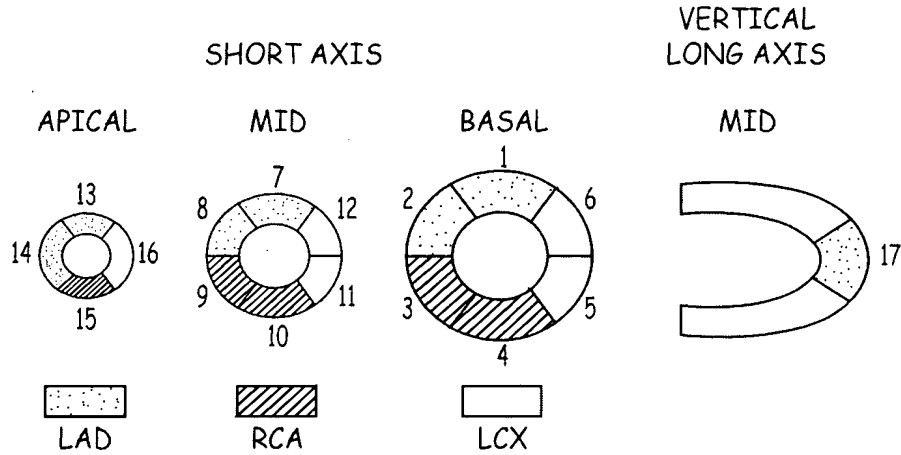

FIG. 3B

LEFT VENTRICULAR SEGMENTATION



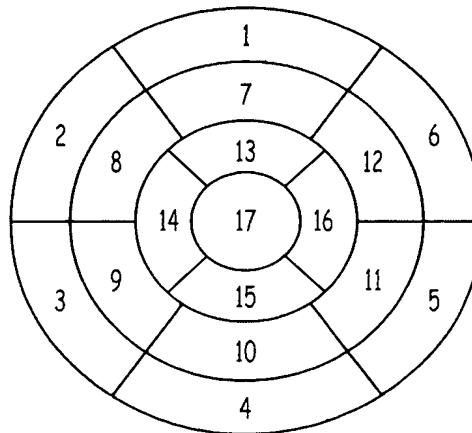

- | | | |
|------------------------|-----------------------|---------------------|
| 1. basal anterior | 7. mid anterior | 13. apical anterior |
| 2. basal anteroseptal | 8. mid anteroseptal | 14. apical septal |
| 3. basal inferoseptal | 9. mid inferoseptal | 15. apical inferior |
| 4. basal inferior | 10. mid inferior | 16. apical lateral |
| 5. basal inferolateral | 11. mid inferolateral | 17. apex |
| 6. basal anterolateral | 12. mid anterolateral | |

6 / 17

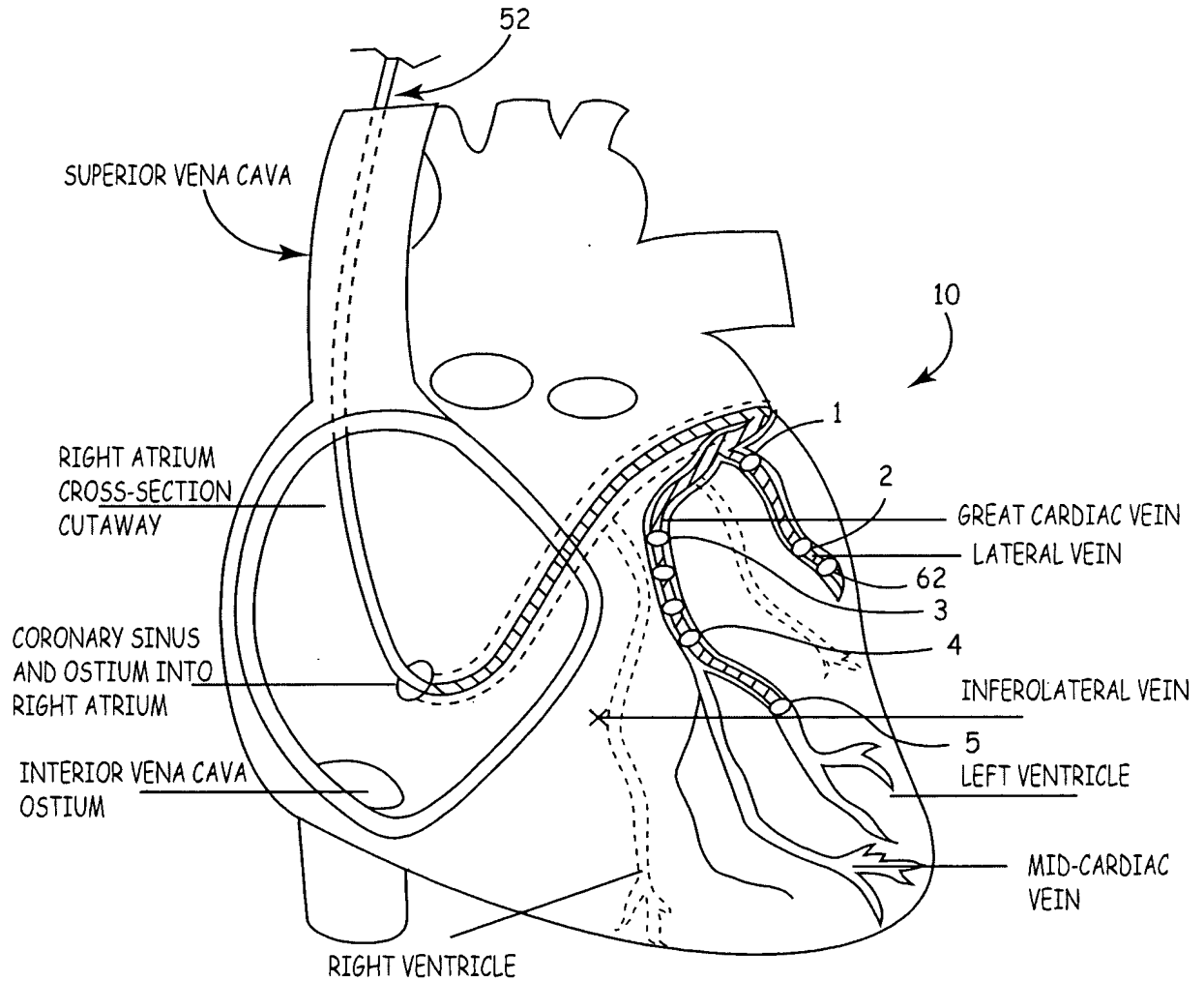

FIG. 3C

7/17

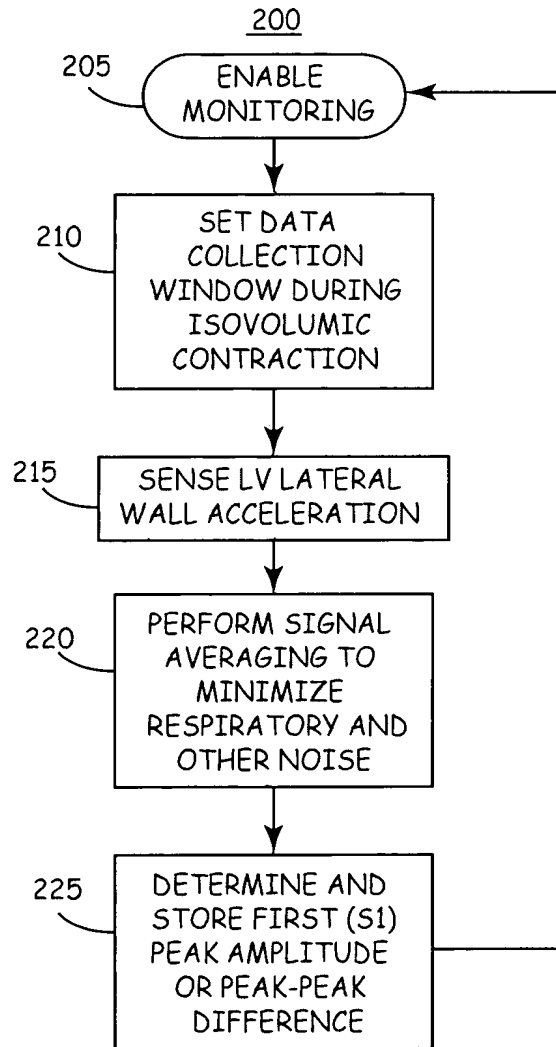

FIG. 4

8/17

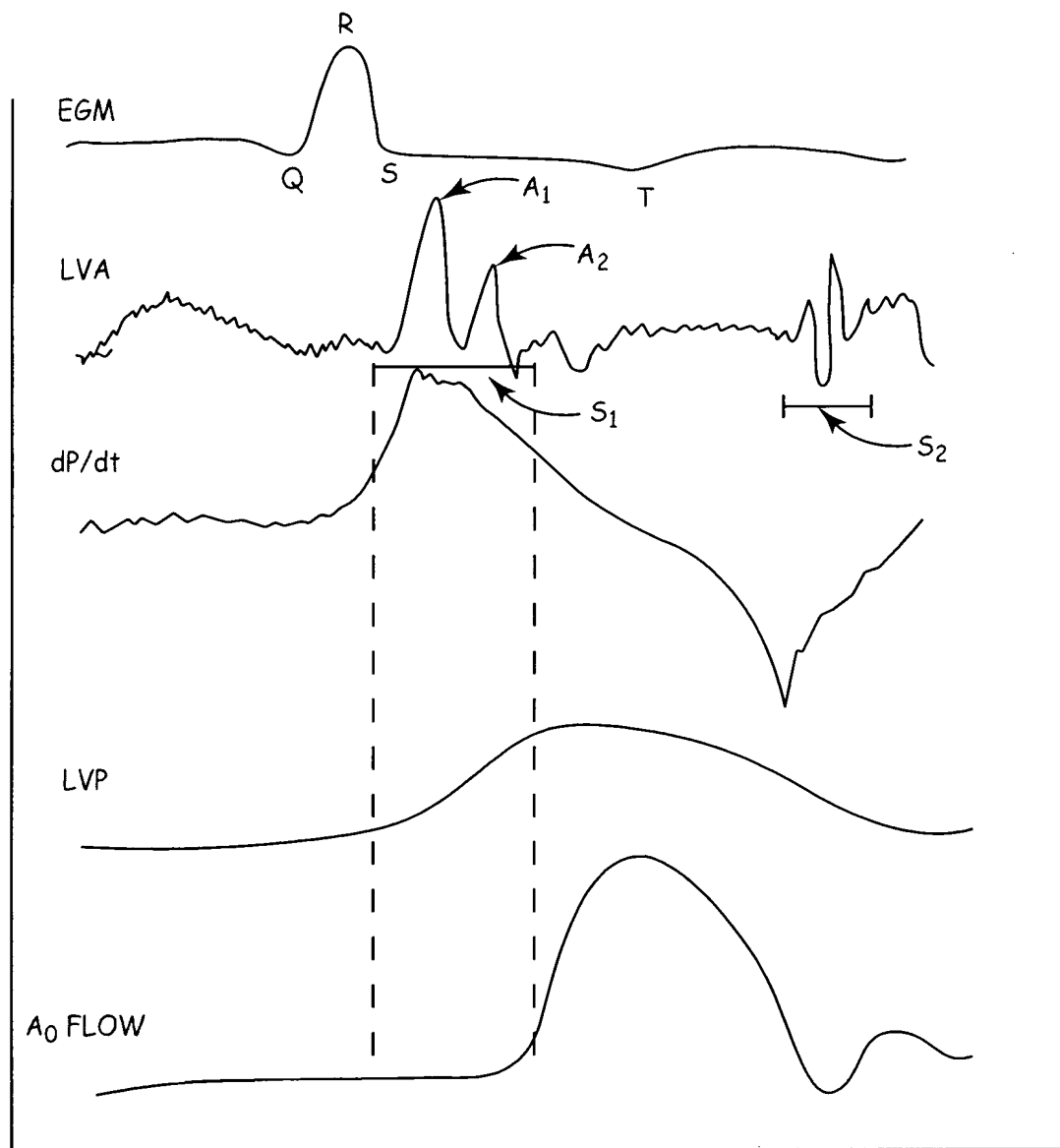

FIG. 5

9/17



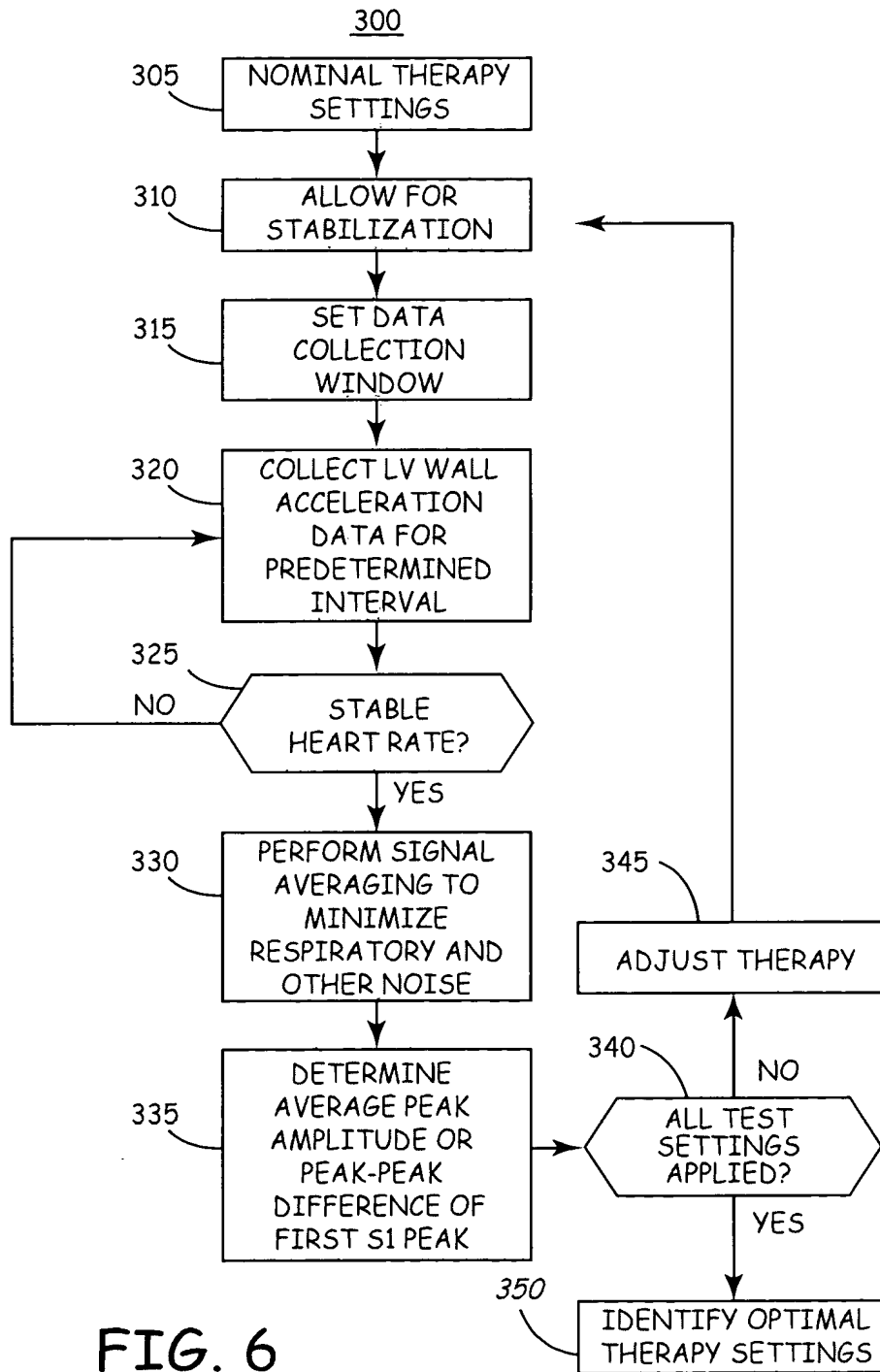

10/17

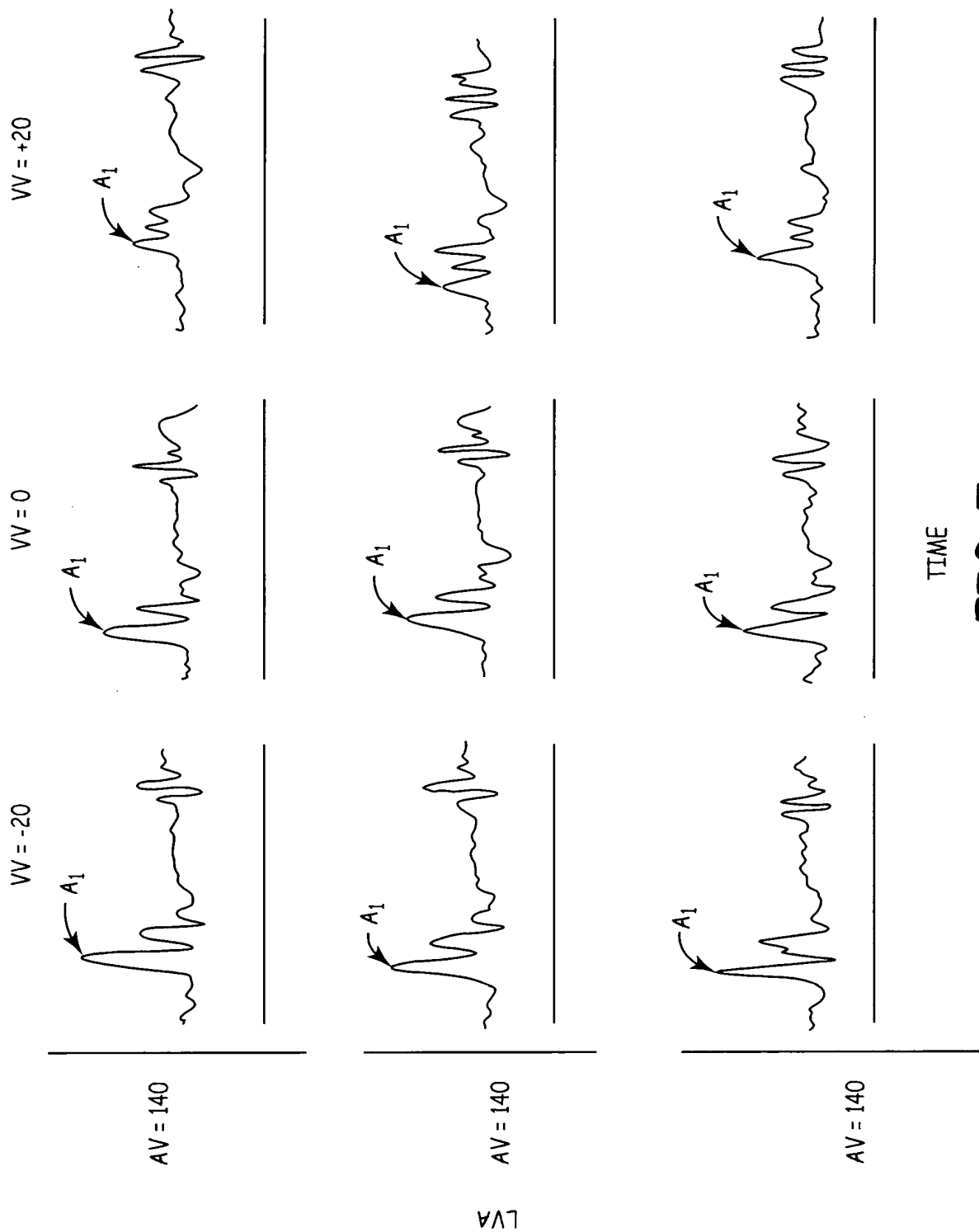

FIG. 7

11/17

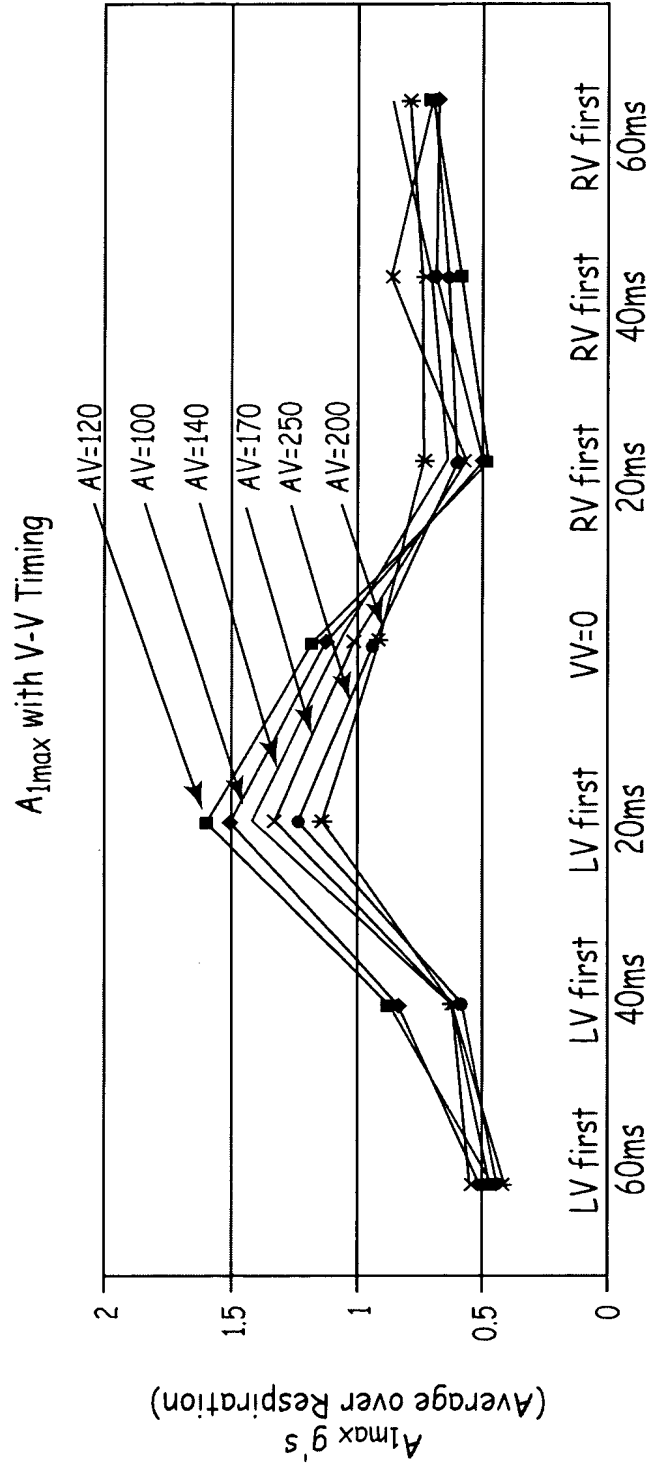

FIG. 8

12/17

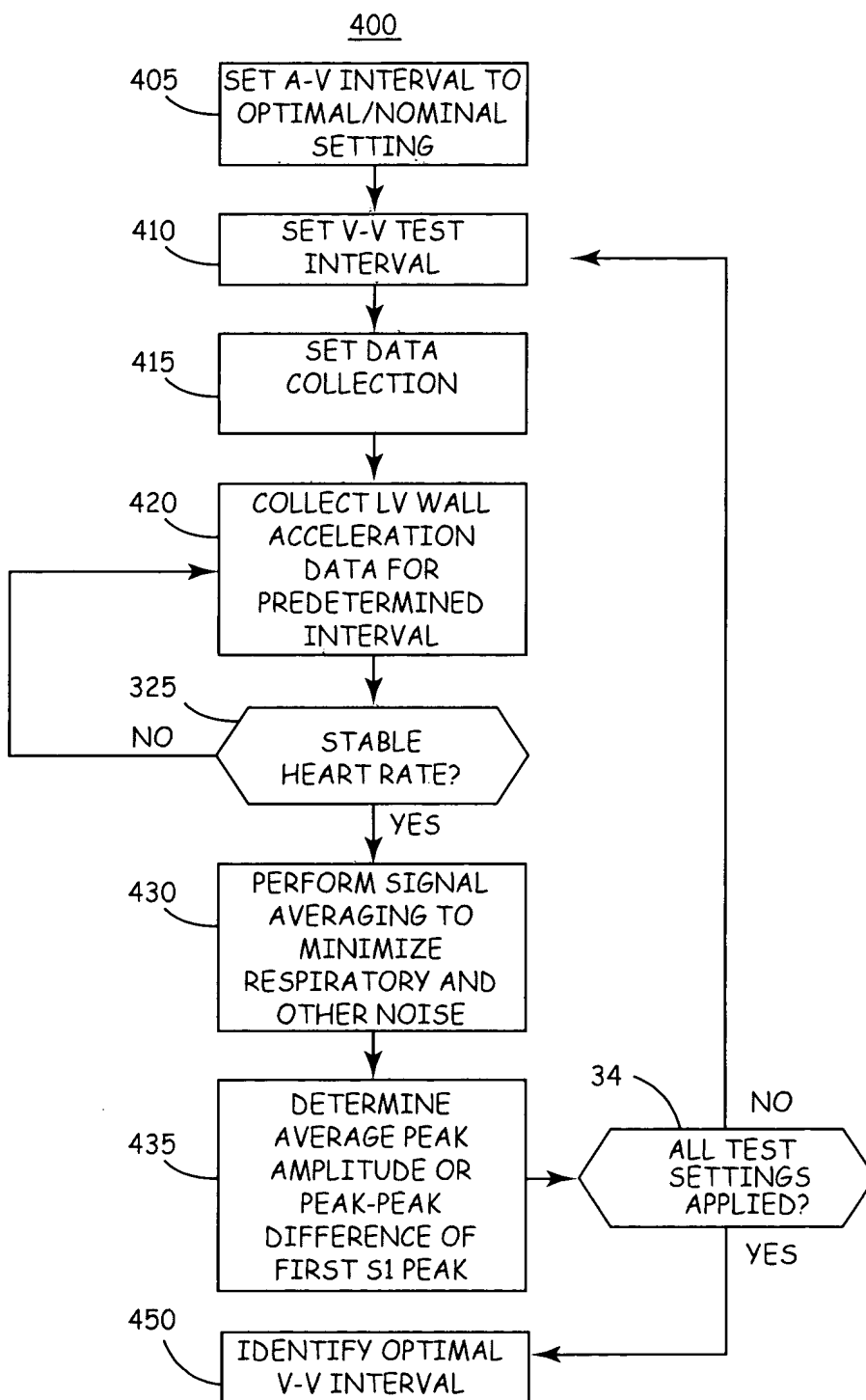

FIG. 9

13/17

500

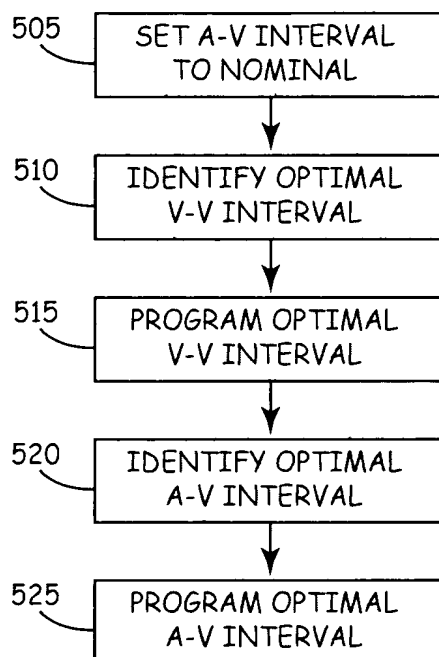

FIG. 10

14/17

FIG. 11

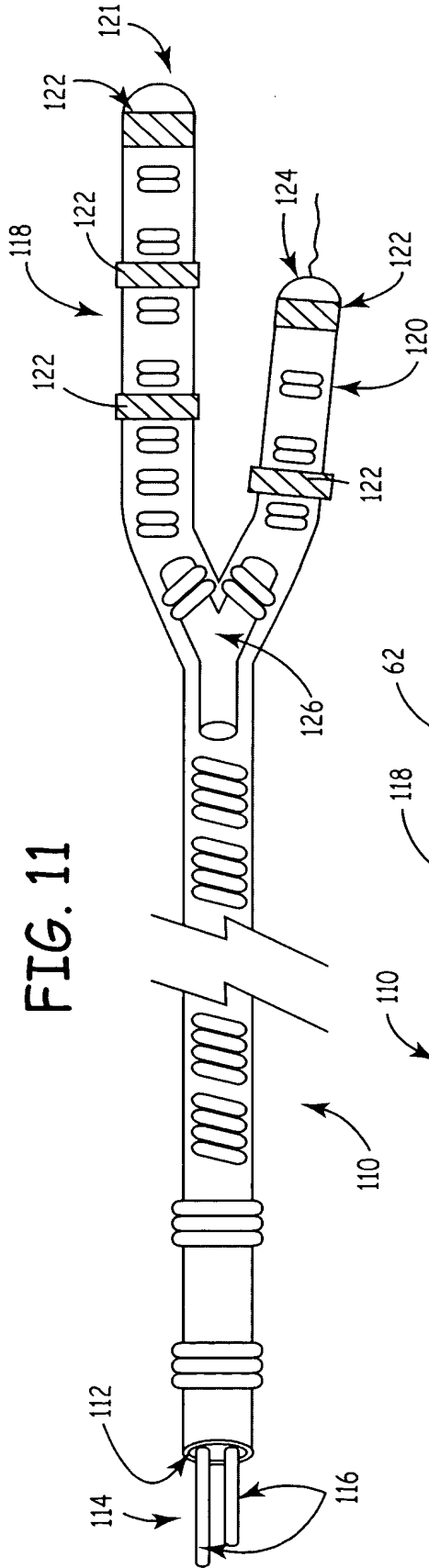

FIG. 12A

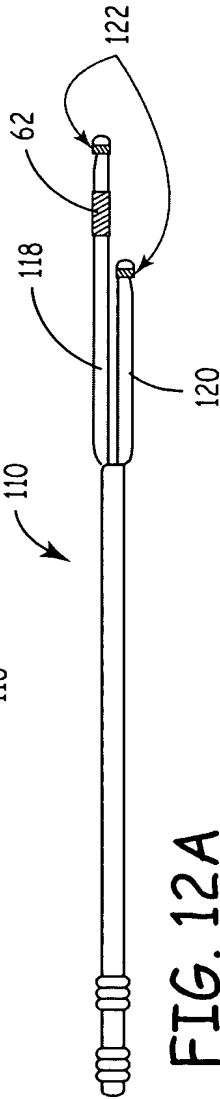

FIG. 12B

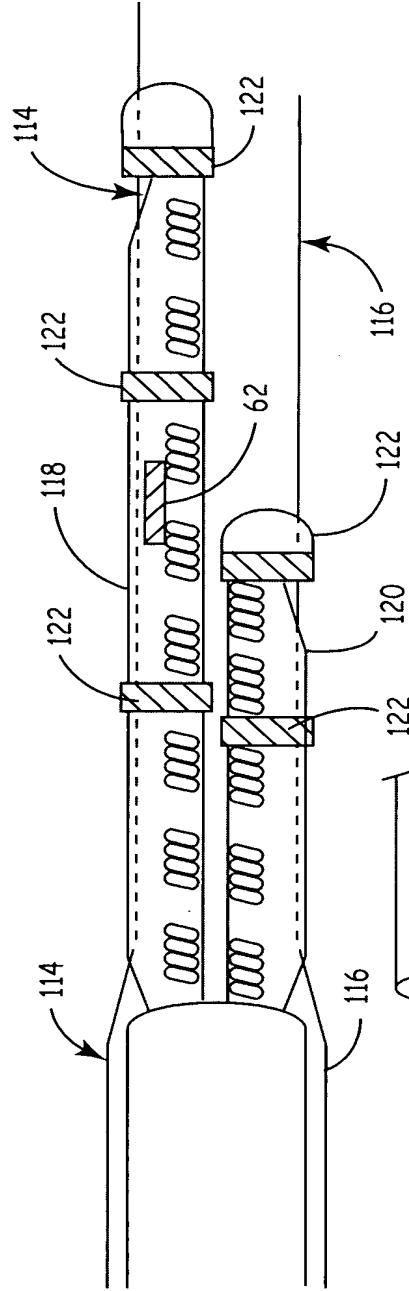

FIG. 12C



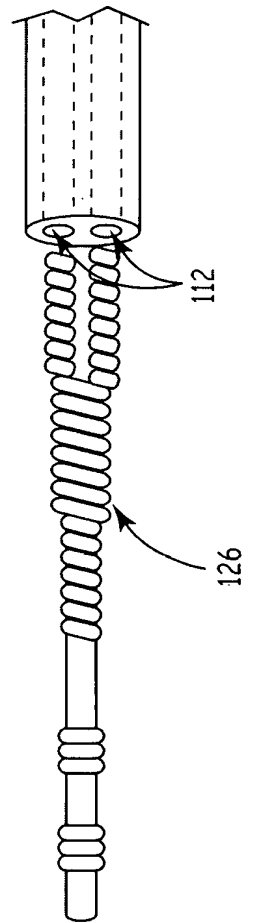

15/17

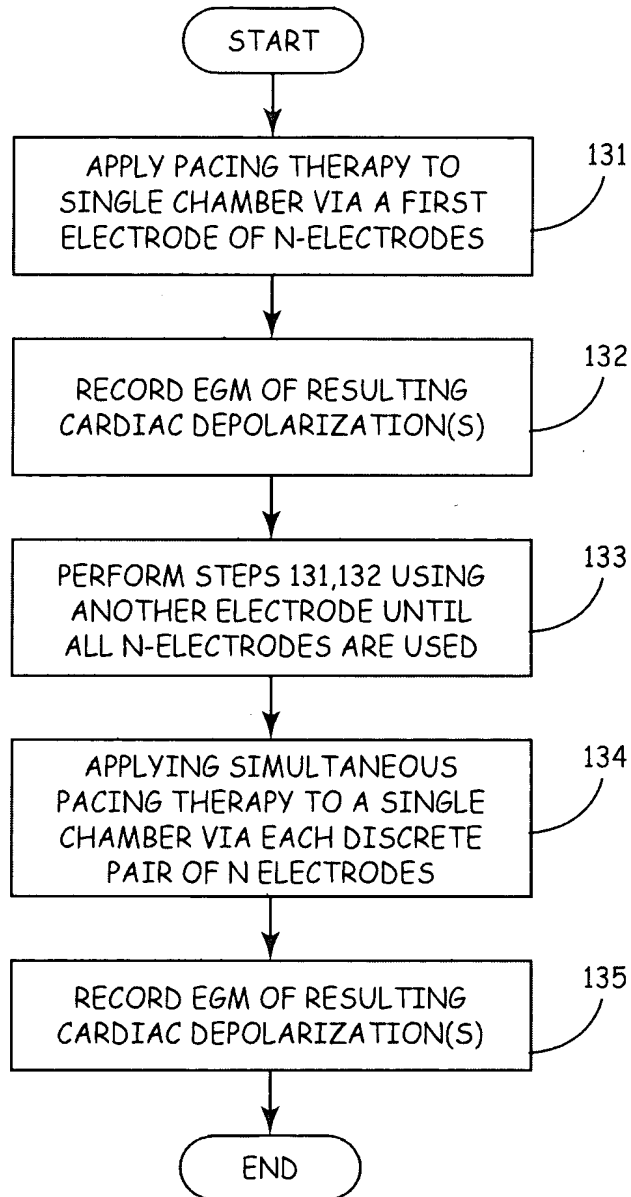

FIG. 13

16/17

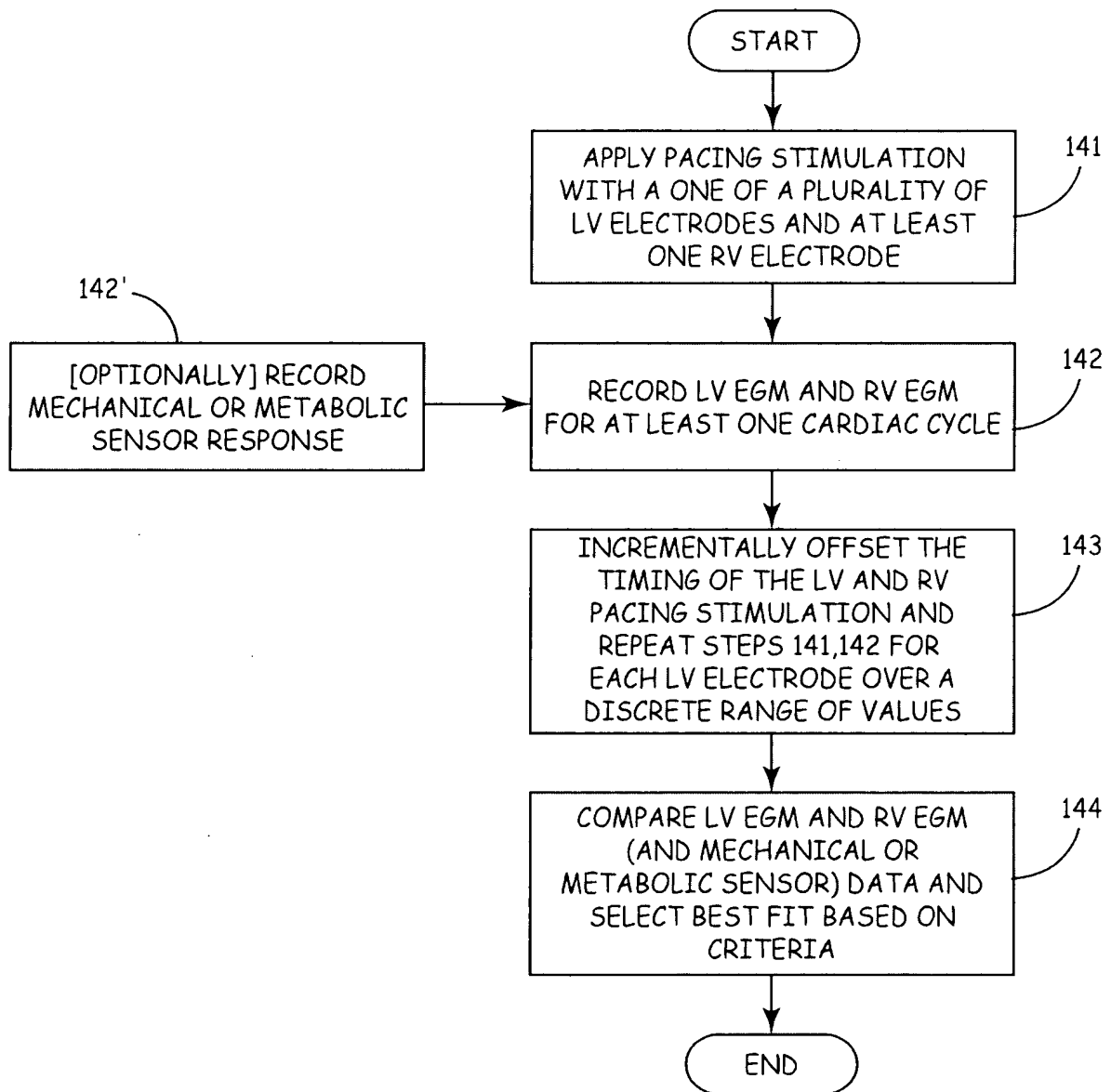

FIG. 14

17/17

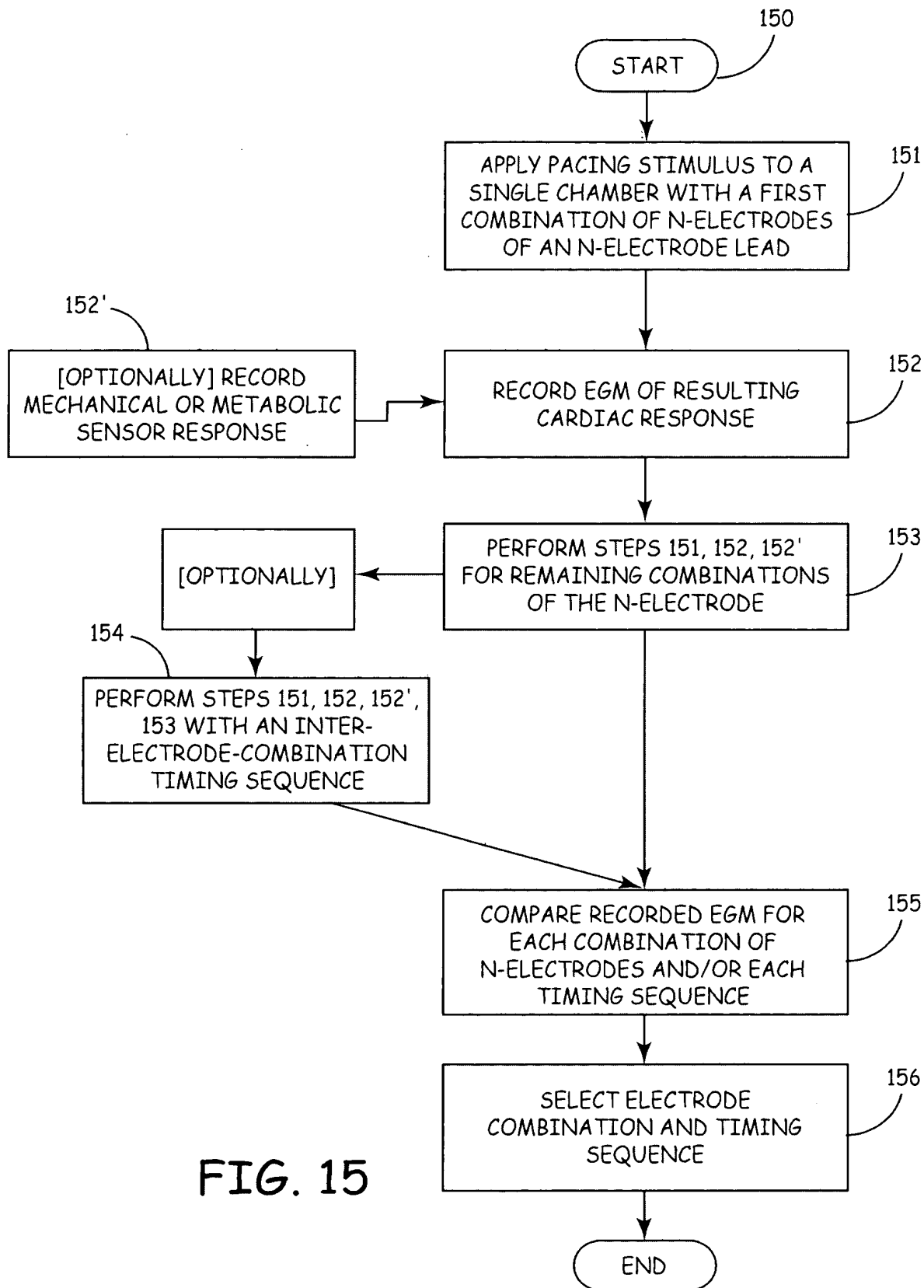

FIG. 15